

PATIENT NAME	PATIENT ID	DATE OF SCAN	MODALITY
AAQIB	PID-000023	2026-01-19	MRI (T2-FLAIR)
AGE / GENDER	CONTACT	REFERRING PHYSICIAN	INSTITUTION
22 Years / Male	N/A	Self-Referral / Direct	NeuroScan Clinic

PRIMARY DIAGNOSIS

**CRITICAL FINDING: TUMOR
DETECTED**

CONFIDENCE SCORE

97.0%

URGENCY LEVEL

CRITICAL

Based on AI Multi-Model Analysis (EfficientNet + SVM)

DIAGNOSTIC IMAGING PROTOCOL

Visual analysis performed by autonomous segmentation engine.



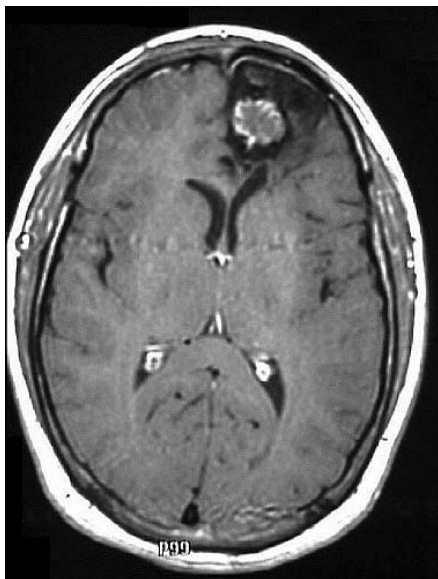

Fig 1. Original Scan (Native)



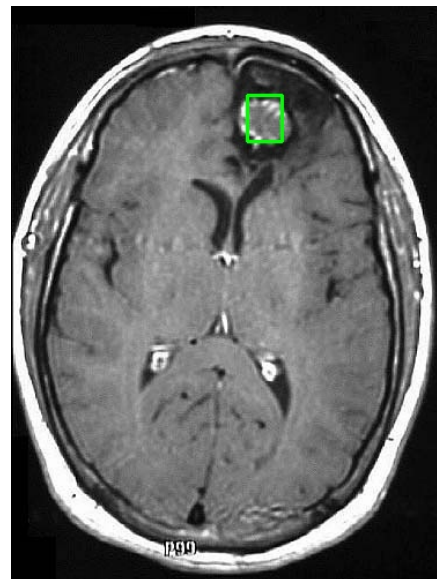

Fig 2. Tumor Localization (AI Detection)

Fig 3. ROI Magnification (x2.0)

TUMOR METRICS

MORPHOLOGY	Irregular/Spiculated
DIMENSIONS	1.9 x 2.5 x 1.6 cm
EST. LOCALIZATION	Left Frontal Lobe
NECROSIS	Absent
VASCULARITY	Hypervascular

CLINICAL INSIGHTS & FINDINGS

AI Generated Observations

- Analysis pending review
- detected: Tumor Detected
- Please verify manually

DISCLAIMER: This automated report is for investigational use only and has not been verified by a certified radiologist. The probability scores and localization boxes are algorithmic estimates. Clinical correlation is mandatory.